



Australasian Division of the International Academy of Pathology Limited

ABN 73 008 593 815

PO Box 74, Cherrybrook, NSW 2126

Tel: +61 2 9894 6811 www.iap-aus.org.au

Slide Seminar:

FNA Casebook Pt 3: Lymph node and Thyroid

Case 1 – 9

Chair of the Session

Stephen Peyton

Head of Cytology and ASC President, QML Pathology, Murarrie, QLD, Australia

Keynote Speaker

Min En Nga

Yong Loo Lin School of Medicine, National University of Singapore &
National University Hospital, Singapore.

Note: All images are subject to copyright and are only for personal use, and not for sharing or distribution.

Case 1

Pre-auricular lymph node

Clinical History: A 46 year old male. Left pre-auricular lymph node

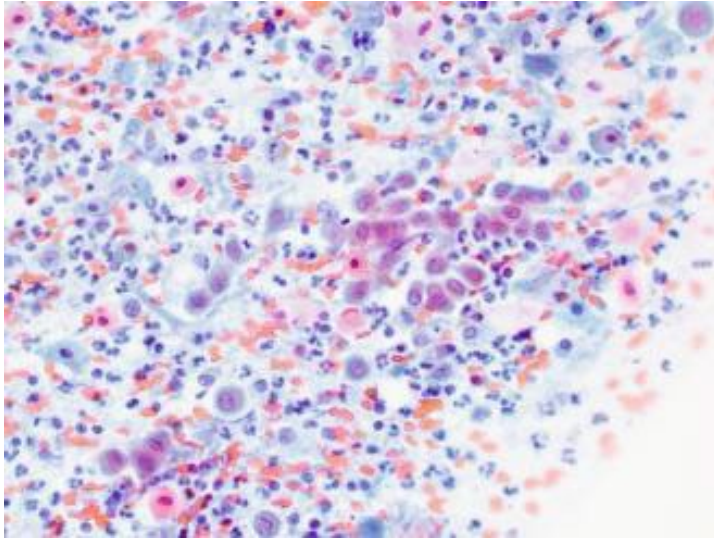

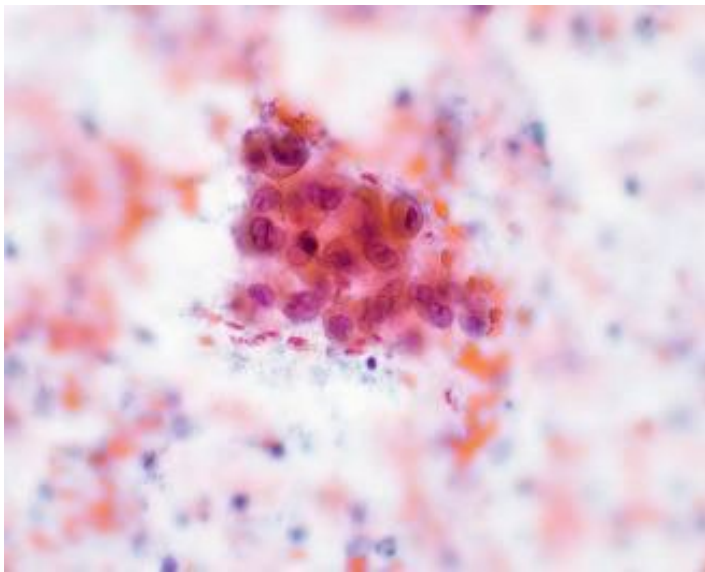

Note: All images are subject to copyright and are only for personal use, and not for sharing or distribution.

Case 2

Cervical lymph node

Clinical History: A 41 year old male. Right cervical lymph node

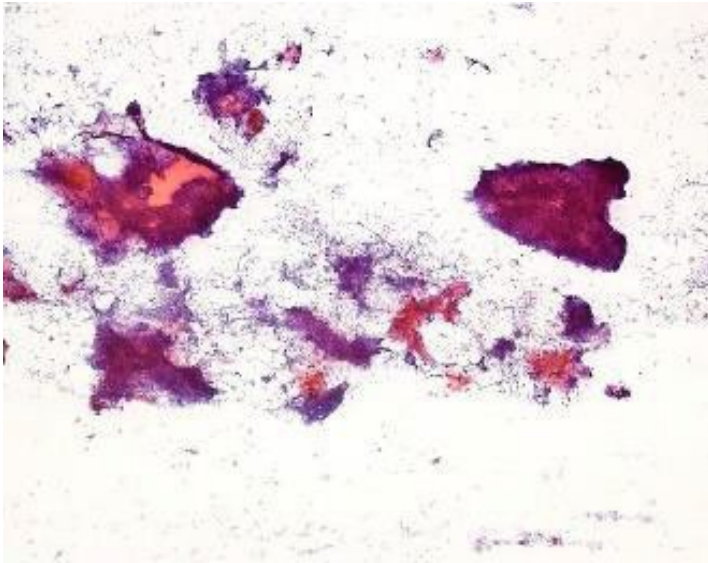

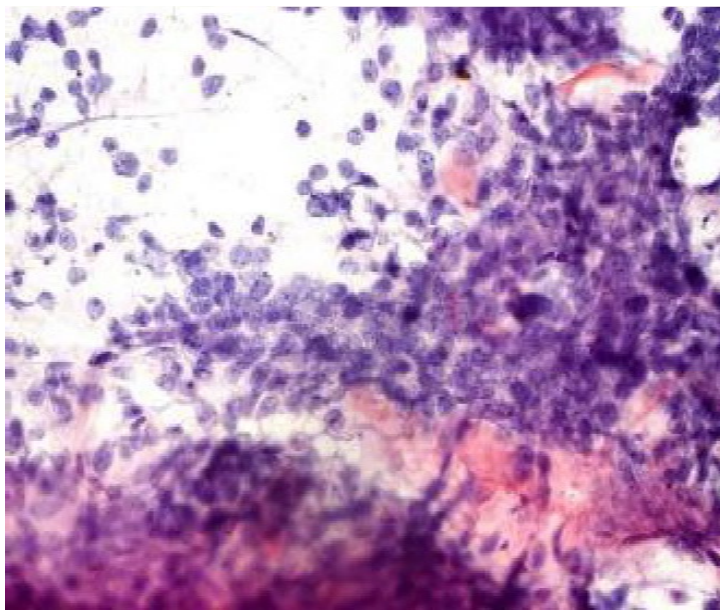

Note: All images are subject to copyright and are only for personal use, and not for sharing or distribution.

Case 3

Inguinal lymph node

Clinical History: A 45 year old male. Left inguinal lymph node excision biopsy imprint

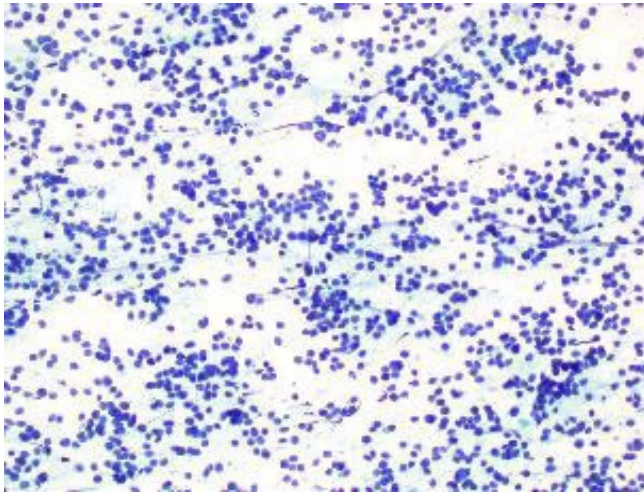

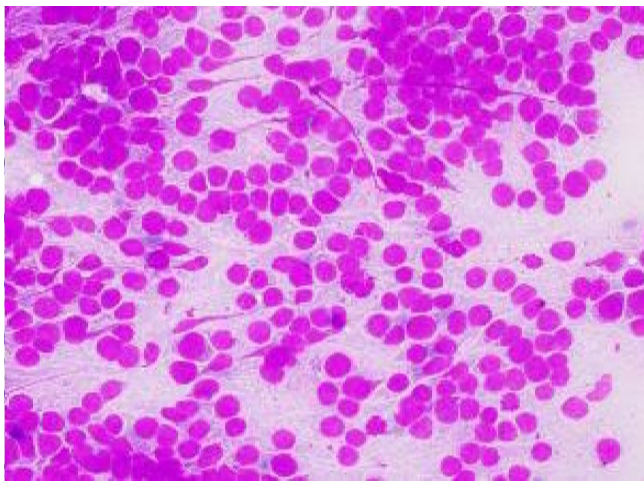

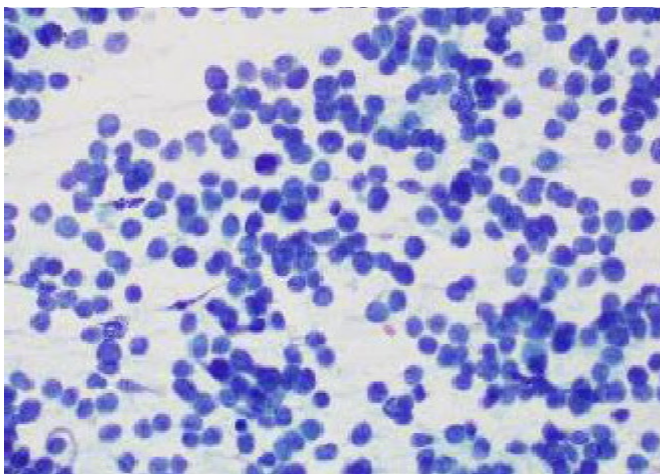

Note: All images are subject to copyright and are only for personal use, and not for sharing or distribution.

Case 4

Submandibular lymph node

Clinical History: A 33 year old male. Right submandibular lymph node

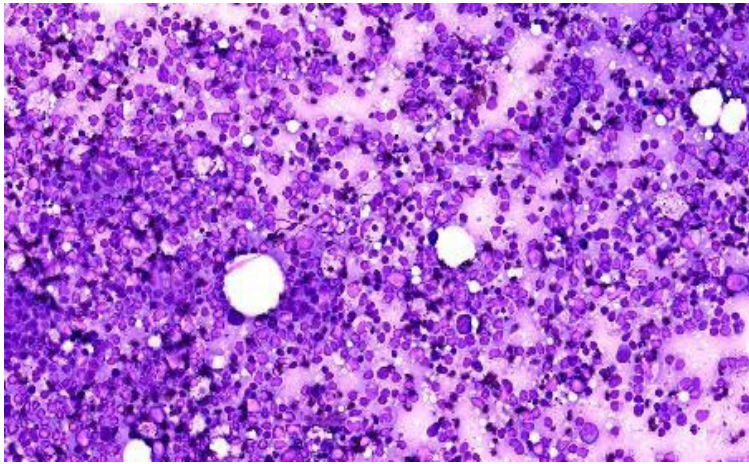

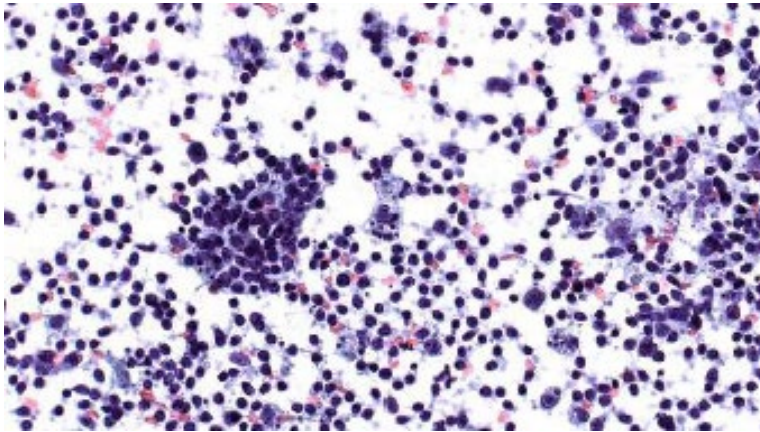

Note: All images are subject to copyright and are only for personal use, and not for sharing or distribution.

Case 5

Cervical lymph node

Clinical History: A 60 year old male. Right cervical lymph node.

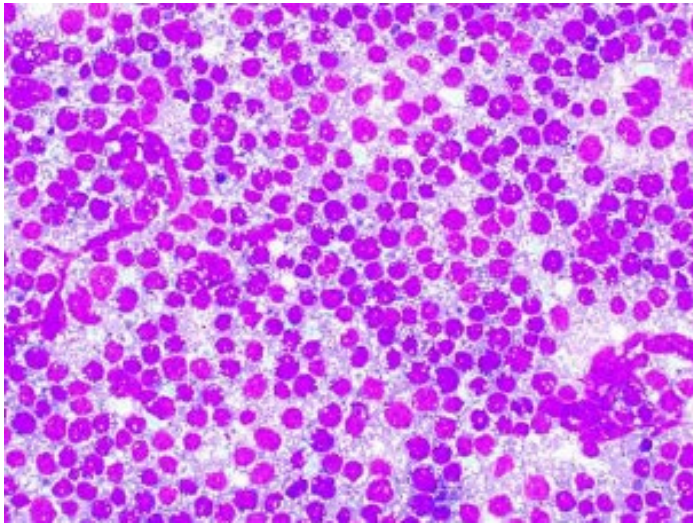

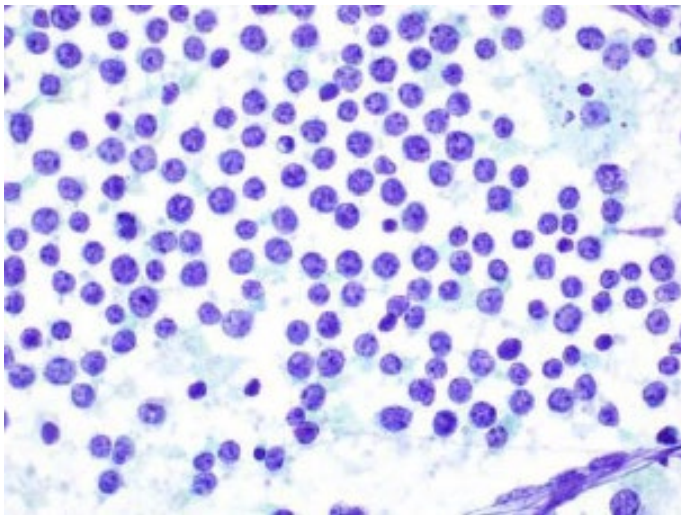

Note: All images are subject to copyright and are only for personal use, and not for sharing or distribution.

Case 6

Thyroid

Clinical History: A 47 year old female. Left thyroid nodule

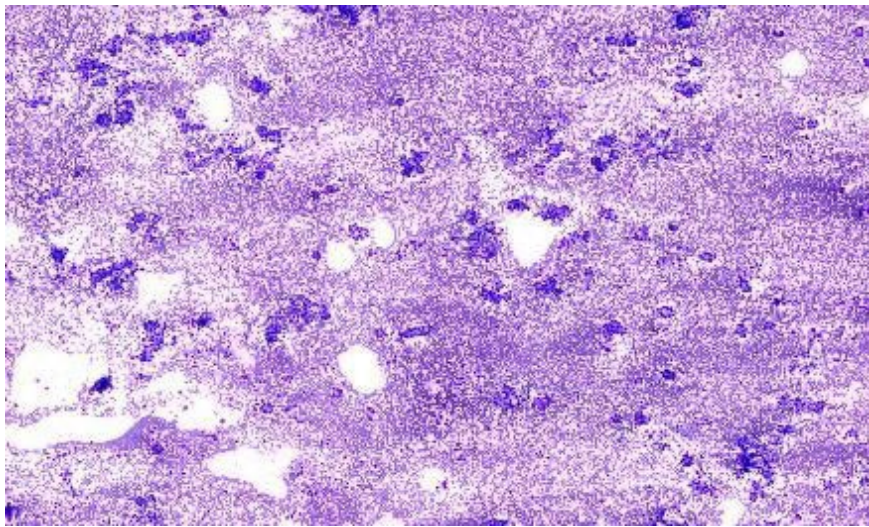

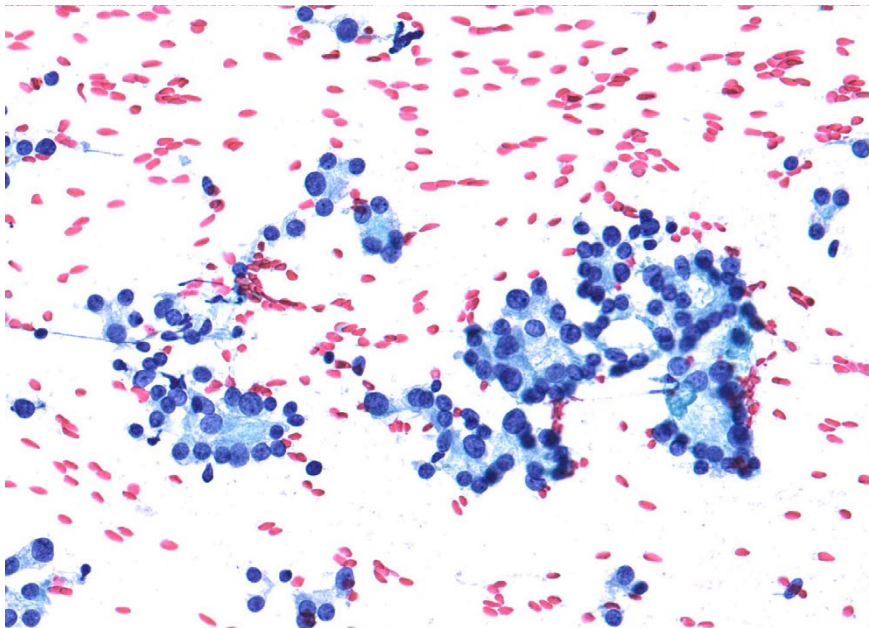

Note: All images are subject to copyright and are only for personal use, and not for sharing or distribution.

Case 7

Thyroid

Clinical History: A 62 year old male. Right thyroid nodule

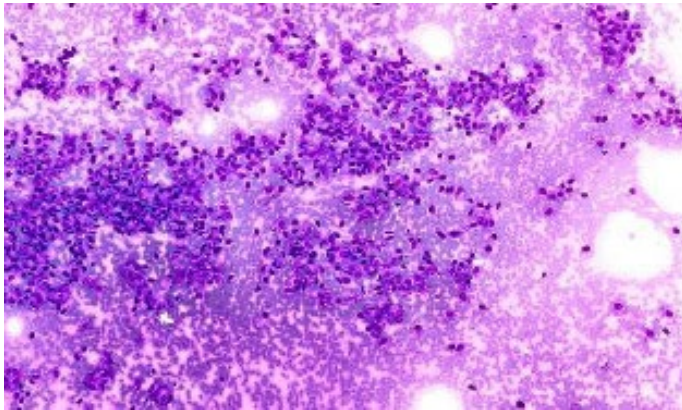

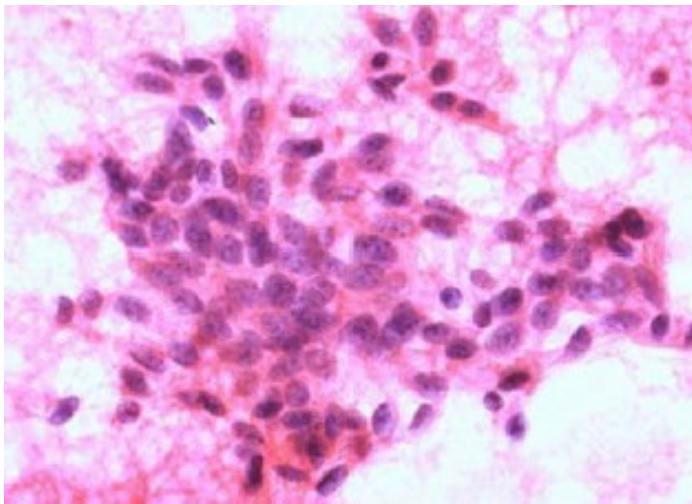

Note: All images are subject to copyright and are only for personal use, and not for sharing or distribution.

Case 8

Thyroid

Clinical History: A 46 year old female. Left thyroid nodule

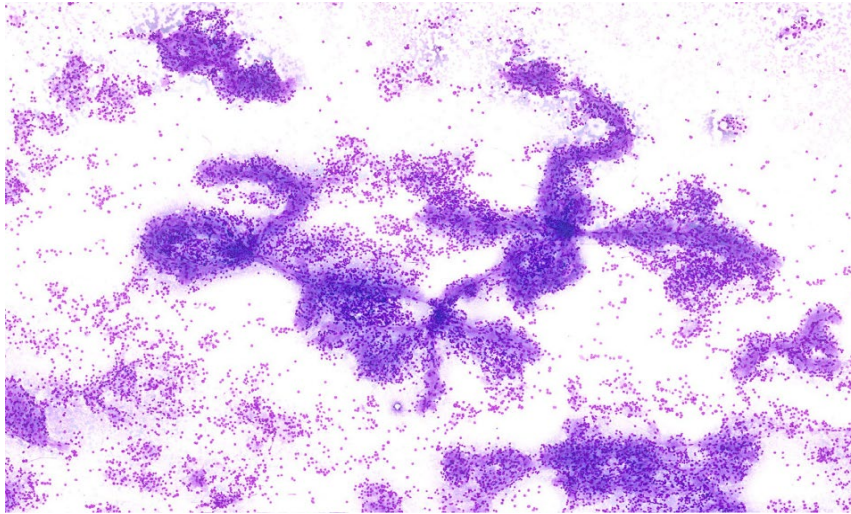

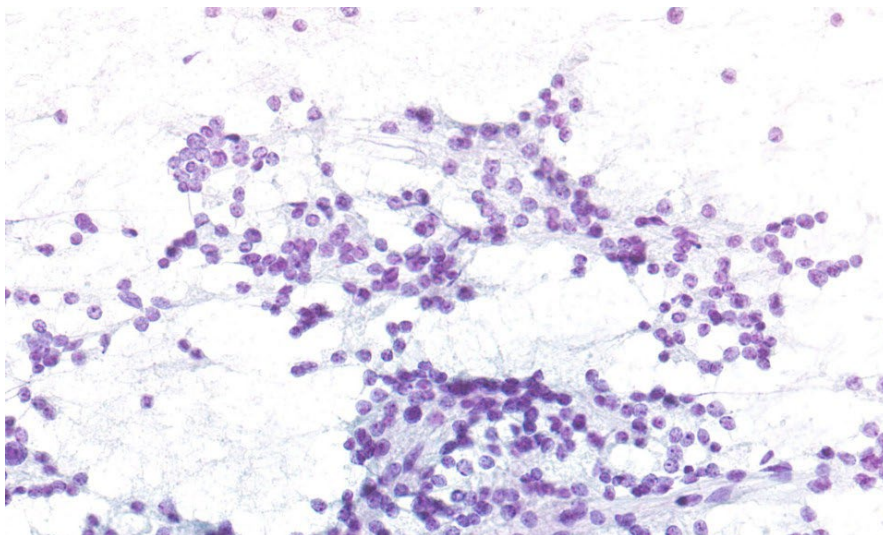

Note: All images are subject to copyright and are only for personal use, and not for sharing or distribution.

Case 9

Thyroid

Clinical History: A 39 year old female. Right thyroid nodule



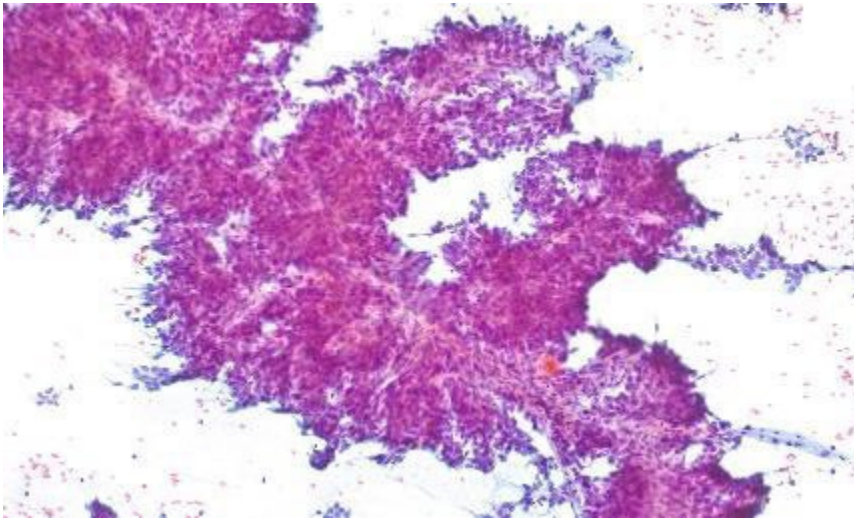

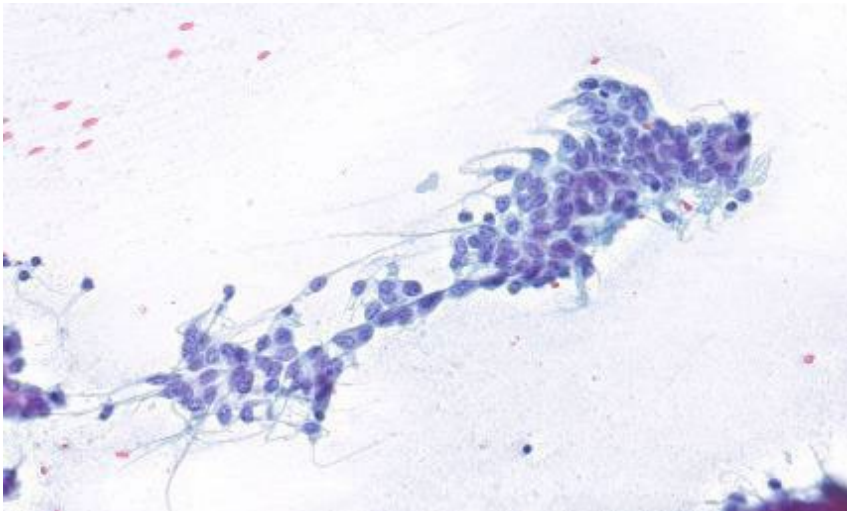

Note: All images are subject to copyright and are only for personal use, and not for sharing or distribution.